Name:

Date:

Anatomy of the Eye



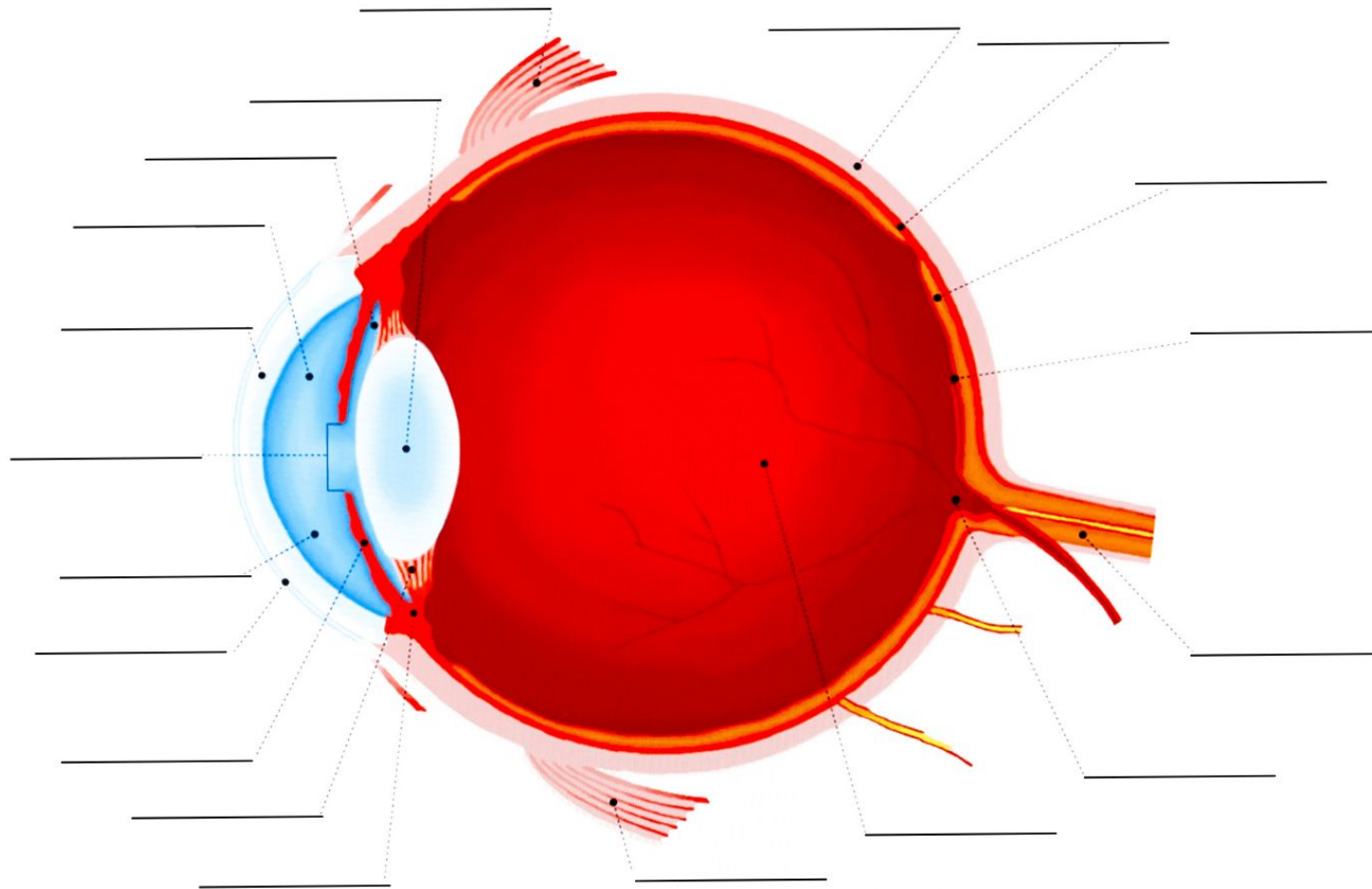

Word Bank

Anterior chamber Lens Iris Retina Fovea Conjunctiva Papilla Viterous body Lateral rectus muscle
Pupil Suspensory ligament Choroid Optic nerve Aqueous humor Ciliary body Cornea Medial rectus muscle
Posterior Chamber Sclera