Anatomy of the Large Intestine



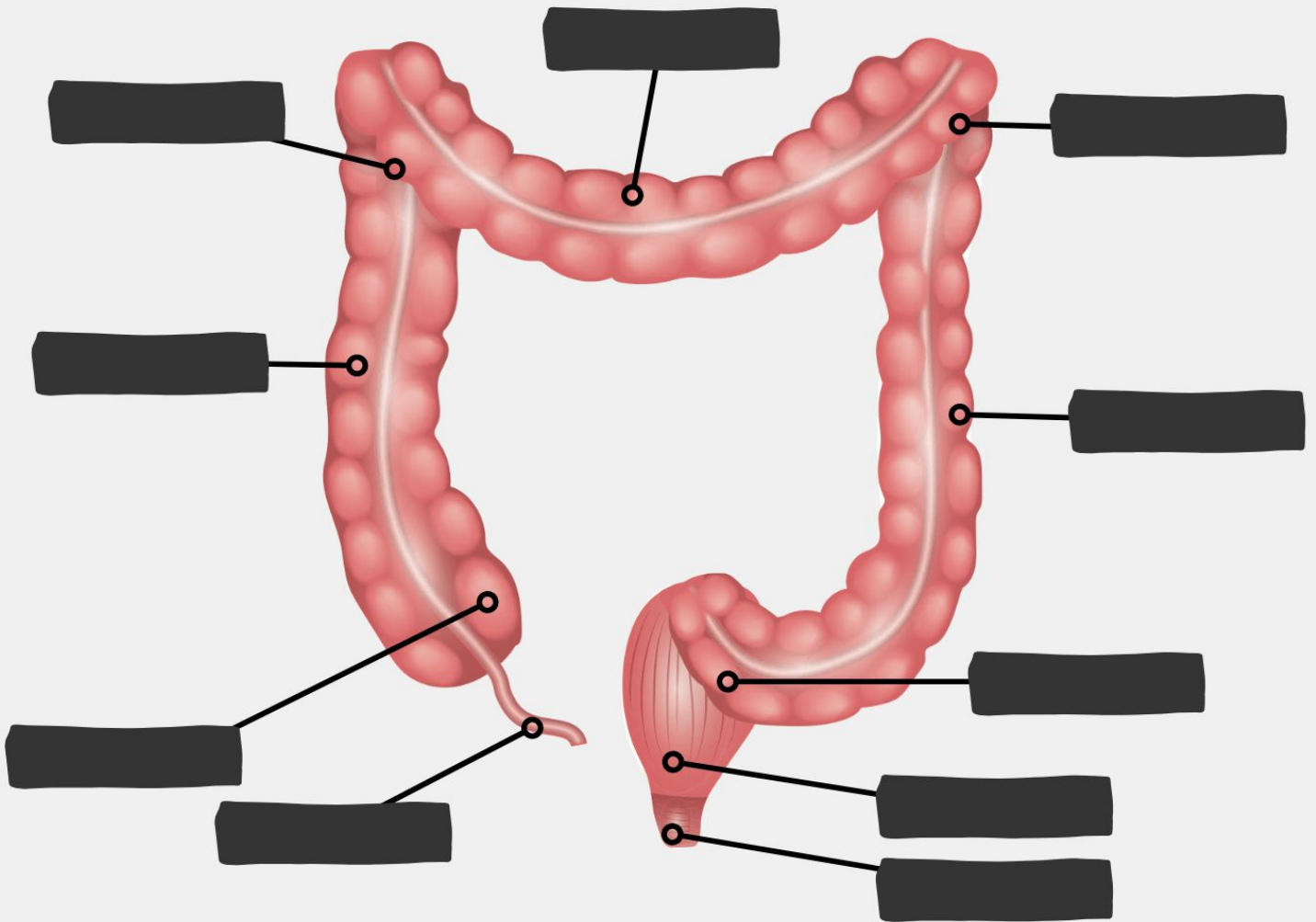

Word Bank

Cecum Anus Rectum Descending colon Ascending colon
Transverse colon Right hepatic flexure Left splenic flexure
Sigmoid colon Appendix