Name:

Date:

Anatomy of the Lungs



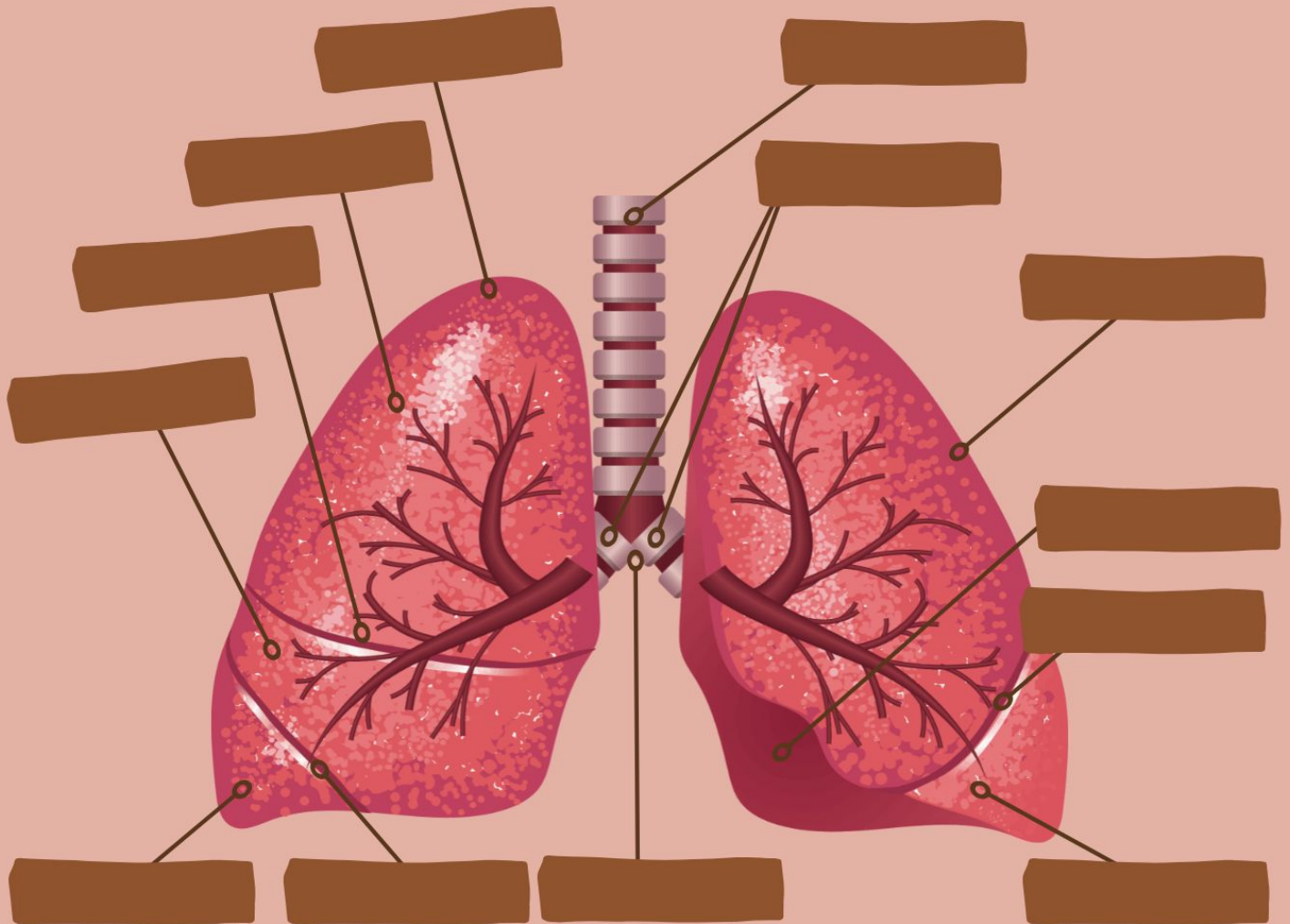

Word Bank

Middle lobe (2x) Inferior lobe (2x) Superior lobe (2x)
Trachea Bronchi Carina of trachea Oblique fissure (2x)
Horizontal fissure Cardiac notch Apex