Name:  
Date:

# Anatomy of the Pancreas



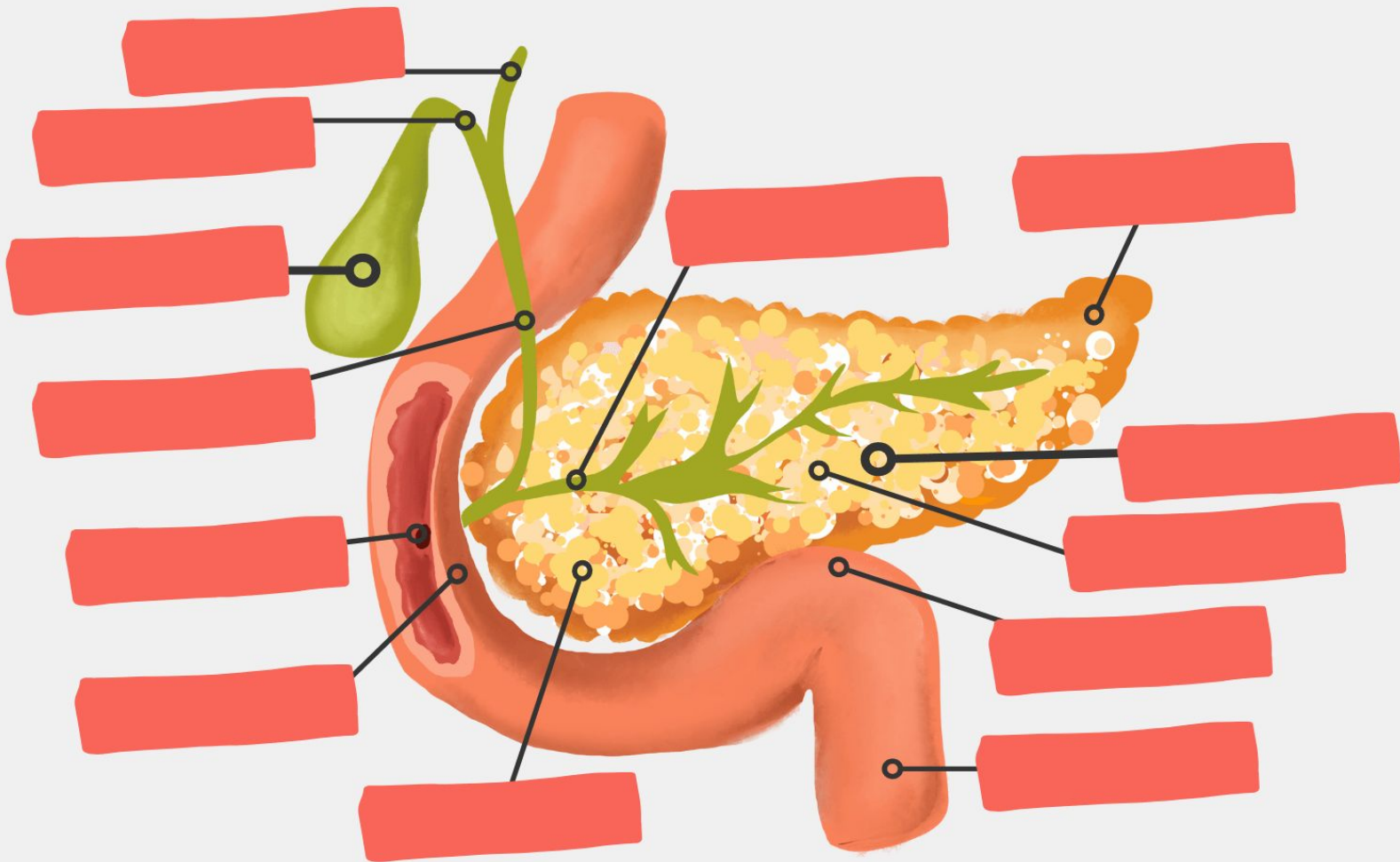

## Word Bank

Minor Duodenal Papilla    Gallbladder    Tail    Body    Head    Duodenum    Jejunum  
Pancreas    Pancreatic Duct    Cystic Duct    Common Hepatic Duct    Common Bile Duct  
Jejunum    Duodenojejunal Flexure