Name:

Date:

Anatomy of the Brain

Sciencenotes.org



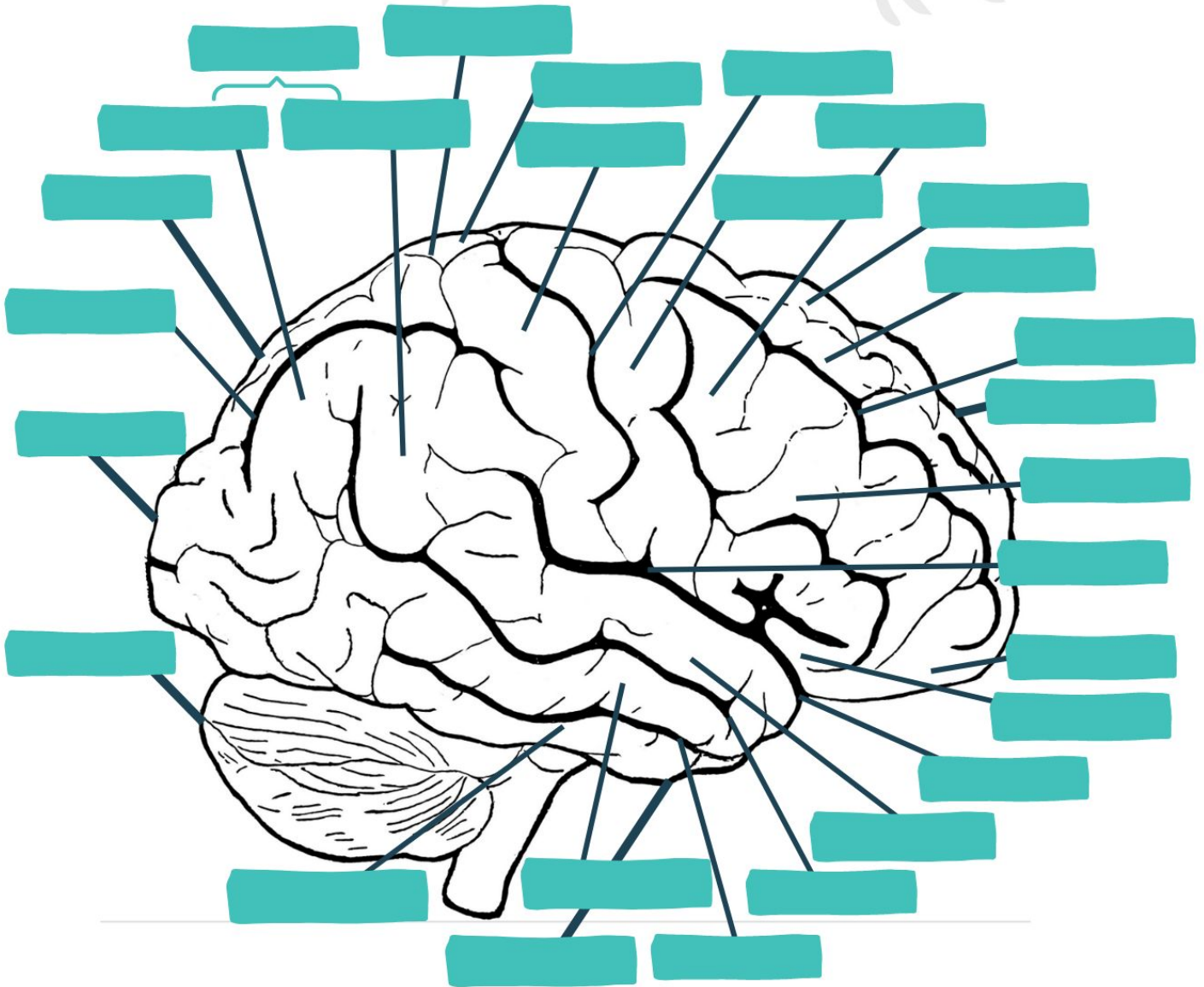

Word Bank

Cerebellum Parietal lobe Frontal lobe Sylvian fissure Middle temporal gyrus Middle temporal sulcus
Central sulcus Frontal eye field Angular gyrus Parietal fissure Occipital lobe Inferior temporal gyrus
Orbital gyrus Broca's motor speech area Precentral gyrus Postcentral gyrus Inferior parietal lobule
Supramarginal gyrus Superior parietal lobule Intraparietal sulcus Sylvian (lateral) sulcus Superior temporal gyrus
Superior temporal sulcus Temporal lobe Superior frontal gyrus Middle frontal gyrus Inferior frontal gyrus
Inferior frontal sulcus