Name:

Date:

Anatomy of the Nose



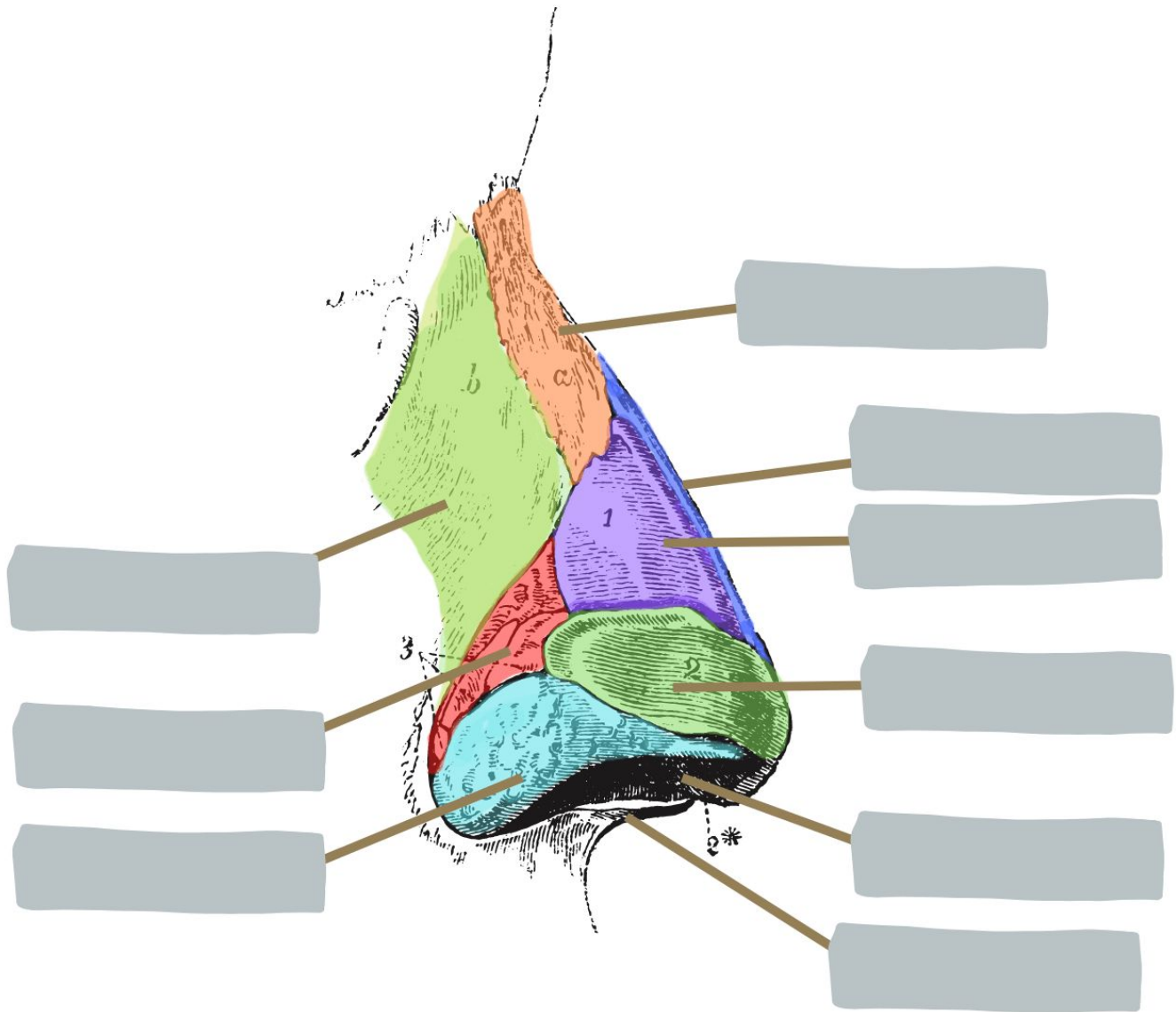

Word Bank

Anterior nasal spine of maxilla Septal cartilage

Nasal bone Maxilla

Minor alar cartilages Alar fibro-fatty tissue

Lateral cartilage

Major alar cartilage Anterior naris