Name:

Date:

ANATOMY OF THE LIPS

Sciencenotes.org



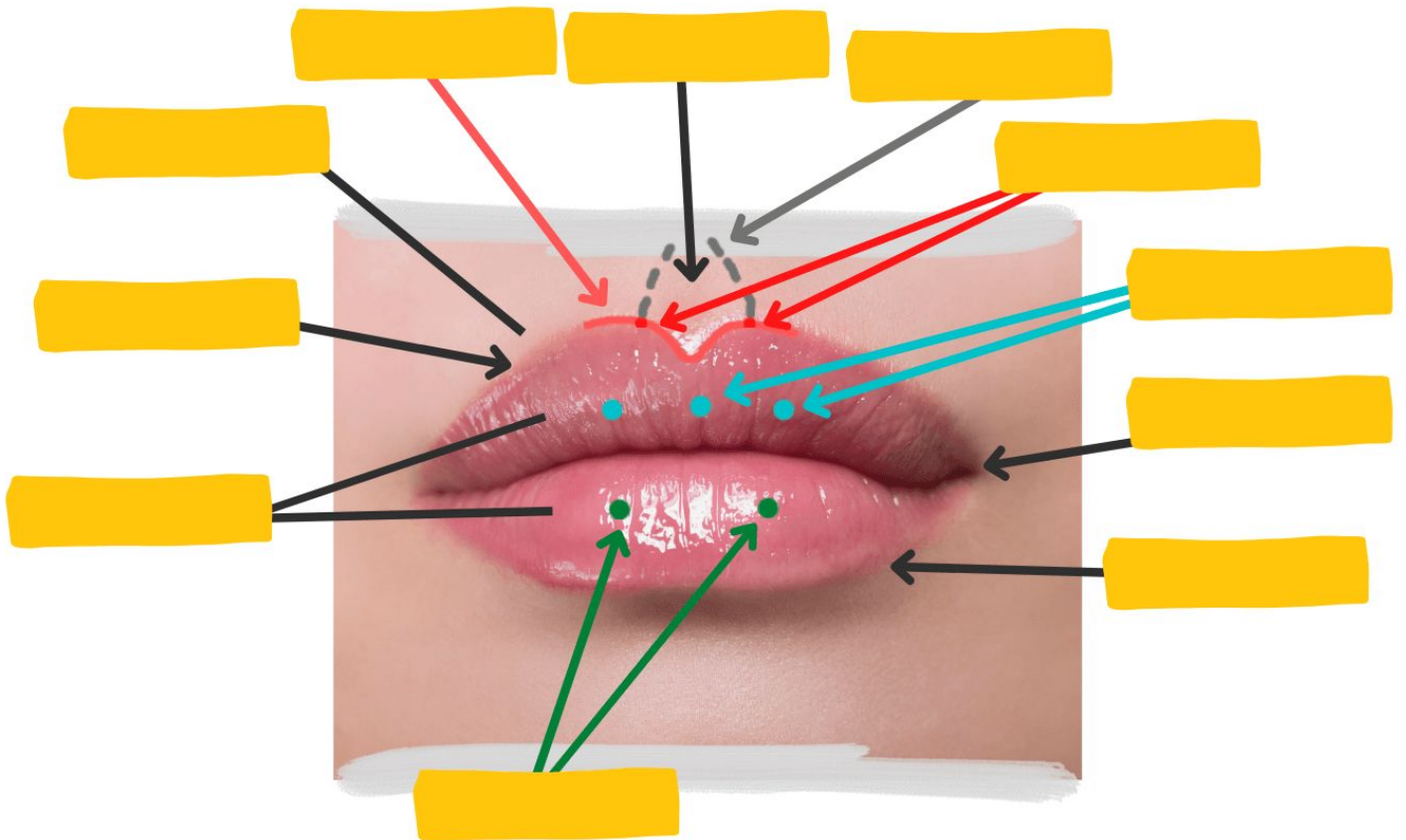

WORD BANK

Lower tubercles Glogau-Klein points Philtrum
Cupid's bow Cutaneous upper lip Lower vermilion
border Oral commissure Upper tubercles Body of
lips Philtral columns Upper vermilion border